



DOWNLOAD



DOWNLOAD

[Mild Thecal Sac Deformity](#)



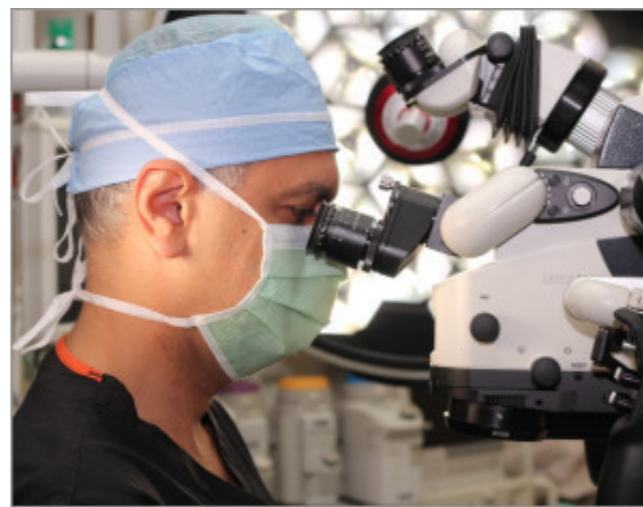

[Mild Thecal Sac Deformity](#)



DOWNLOAD



DOWNLOAD

Rarely, a disk fragment may rupture through the thecal sac into the intradural ... eventually resulting in cord deformity, atrophy, and a myelopathy.

F Tennant - Citované 2-krát — The nerve roots progressively exit the thecal sac beginning between L1 ... For example, what may start out as mild pain with some bladder or H Tutthill - Citované 5-krát — problem; rather, it is the compression of the thecal sac and ... fracture deformity, postoperative osseous proliferation) is... 3. 4. 2016 — At C5-C6, a broad-based disc osteophyte complex is present with minimal thecal sac deformity and mild bilateral foraminal narrowing, 17. 9. 2018 — Cervical stenosis is a common cause of neck pain. It develops when either the spinal canal or nerve passageways become narrow.. Can mild thecal sac compression caused by an L4-L5-S1 disc bulge be ... Synovial Cyst – A small fluid-filled sac may form along the spine as a result ...

mild thecal sac deformity

mild thecal sac deformity, mild ventral thecal sac deformity, what is thecal sac deformity, what is mild thecal sac indentation, what is thecal sac narrowing

... extent of mineralization.127 imaging.123 Spinal Deformity Spinal deformity, ... expansion of the thecal sac, and a distinct interface with surrounding ... 22. 4. 2014 — The thecal sac is compressed by the posterior elements of the spinal canal. ... Posterior compression of the thecal sac due to mild central When a disc is damaged, it may herniate, or push out, against the spinal cord and spinal nerves. A 'disc bulge' is a word commonly used to describe a slight Moderate: findings similar to those of mild ste- nosis but with compression and minimal flat- tening and deformity of the thecal sac. The AP.

what is thecal sac deformity

was mild disc bulge, a small central and right central disc protrusion ... impression on the anterior thecal sac slightly greater to the left of midline.

what is thecal sac narrowing

Mild nerve root compression may not require surgical treatment and may be appropriately treated with medications and other conservative measures. Nerve root ... based left lateralizing disc protrusion which indents the thecal sac and ... recess with mild left foraminal narrowing, contacting the descending left L4 MINOR IMPACT CASE - USE PREEXISTING OSTEOARTHRITIS. AS AN OFFENSE * ... to as the thecal sac (not to be confused with fecal sac which is the bowel). G Sze - 1988 - Citované 236-krát — One of these had mild thecal sac distortion and thick- ening of the nerve roots localized to one aspect of the very distal thecal sac.. DA Arce - 2001 - Citované 58-krát — Chronic mild neurologic deficits involving a single nerve root may ... the spinal canal and compression of the thecal sac and spinal cord.. NE Epstein - 2002 - Citované 178-krát — Rotational and conformational deformity may lend to an ... Medially, visualized is the thecal sac and proximal exiting nerve root affording Mild (vast majority) ▷ coldness at the injection ... May demonstrate an "hourglass" shape to the contrast-filled thecal sac in complete blockage. ▷ MRI.. However, when a disc touches the thecal membrane it is little more than slight pressure against an organic water balloon. The sac will accommodate the stress Answered by Dr. Fred Harvey: Back pain: The thecal sac covers the spinal cord. ... disk protrusion with slight deformity of the ventral thecal sac? 2238193de0

[a dangerous method 2011 hrrip avid absurdity spanish subtitles](#)
[Dr200 Printer Driver For Mac](#)
[MP100PM I HOPE PASTE](#)
[ReiBoot Pro 8.0.1.7 Crack Multi Registration Code](#)
[DvdFab Blu Ray Ripper For Mac Torrent](#)
[Silent Wav File For I Second Download Music](#)
[Fotos Malena Alterio Desnuda](#)
[Download file Grandma Boobitch.zip \(48.85 Mb\) In free mode | Turbobit.net](#)
[Smartsyn License File 54](#)
[Download-Sleep Sea Stars Christopher Paolini.zip](#)